Longissimus
cervicis

Levator scapulae

Longissimus capitis

Trapezius



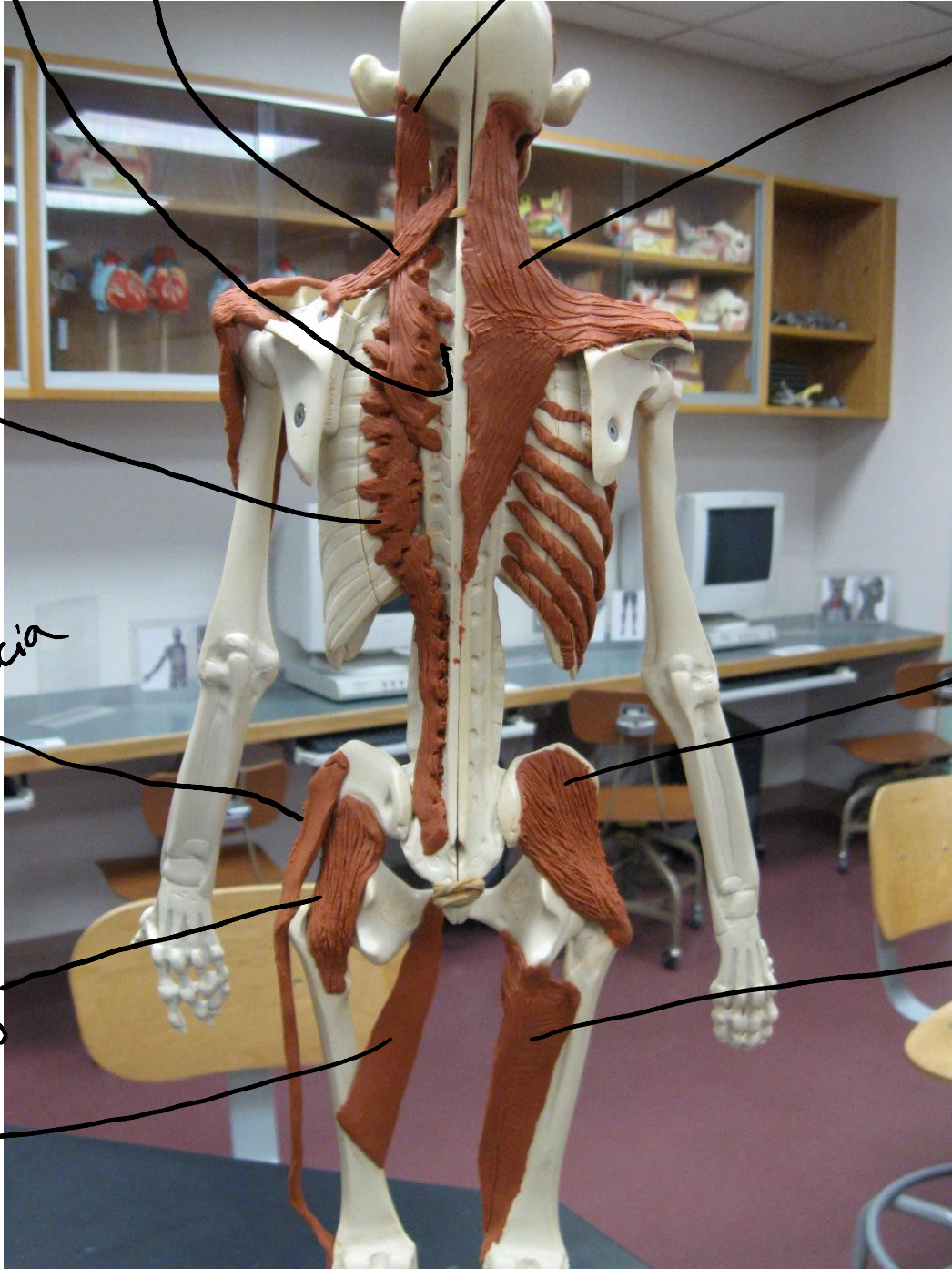

Longissimus
thoracis

Tensor fascia
latae

Gluteus
medius

Gluteus
minimus

Adductor
magnus

Adductor
longus



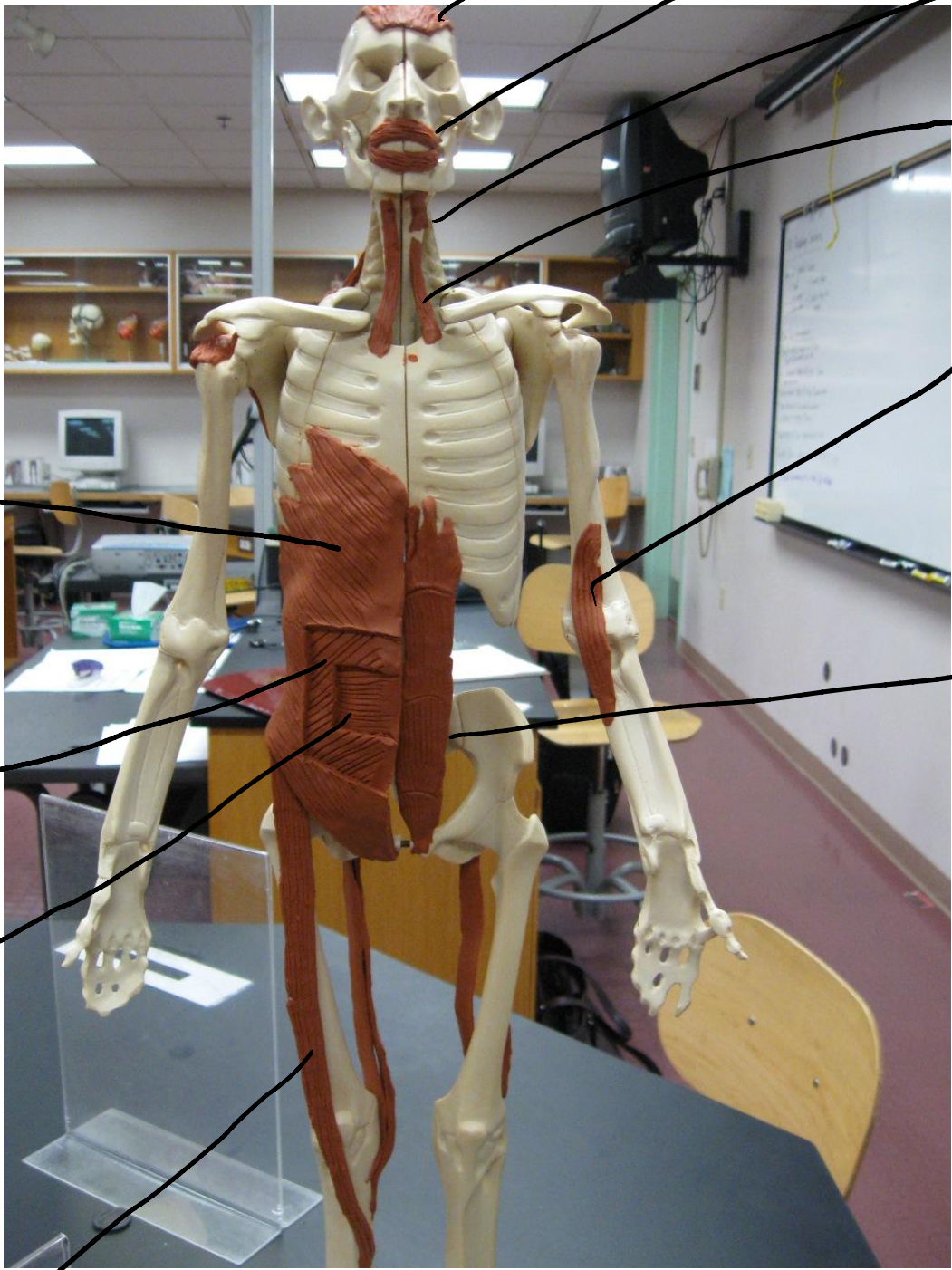

Frontalis

orbicularis oris

thyrothyroid

Sternothyroid

Brachialis

Rectus abdominus

External oblique

Internal oblique

Transversus abdominus

Sartorius



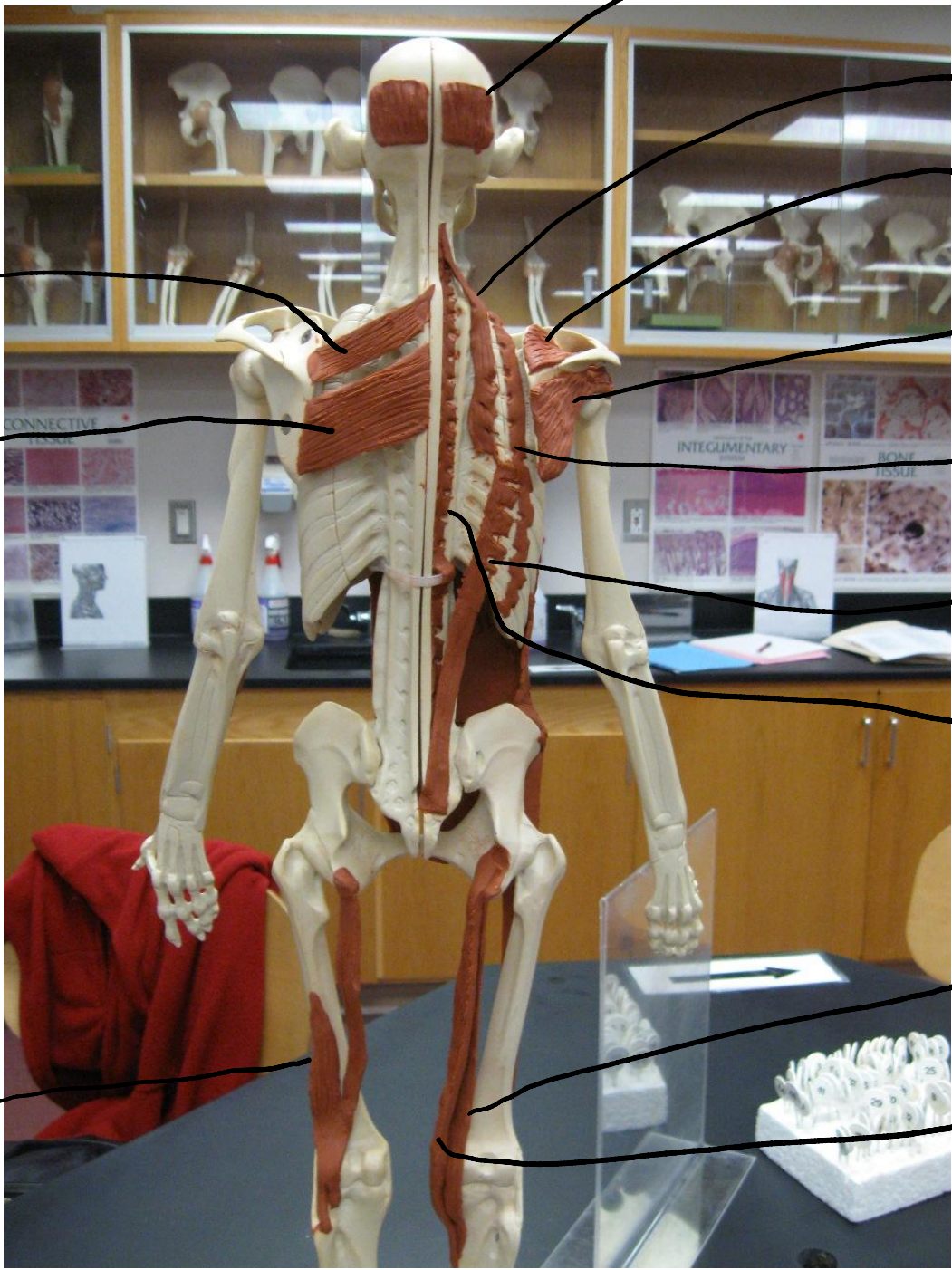

occipitalis

Mioecostalis cervicis

supraspinatus

Infraspinatus

Ileoecostalis thoracis

Ileoecostalis lumborum

Multifidus

Semimembranosus

semitendinosus

Rhomboid minor

Rhomboid major

Biceps femoris



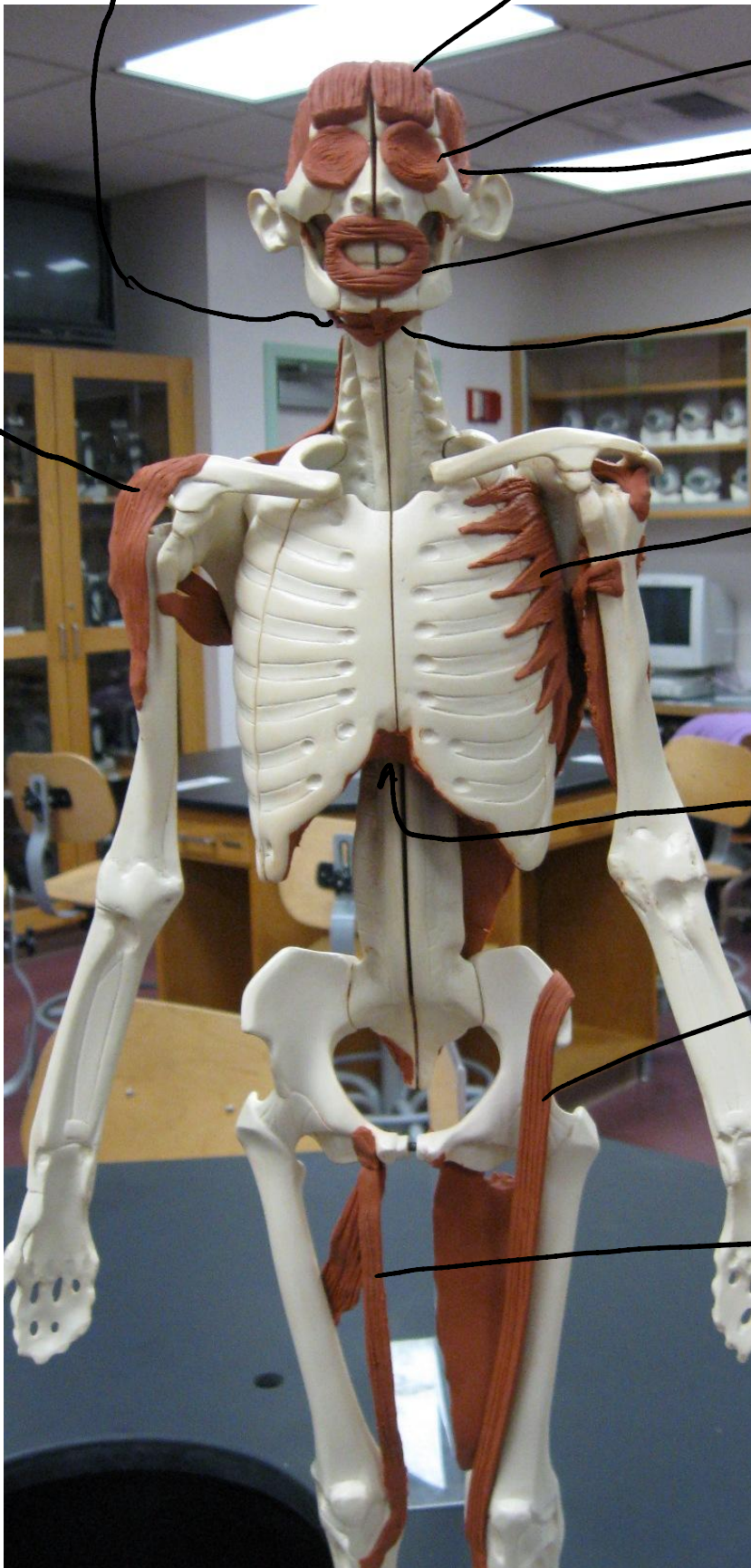

Digastric

frontalis

Orb. oculi

Temporalis

orb. oris

mylohyoid

Deltoid

Serratus anterior

Diaphragm

Sartorius

gracilis





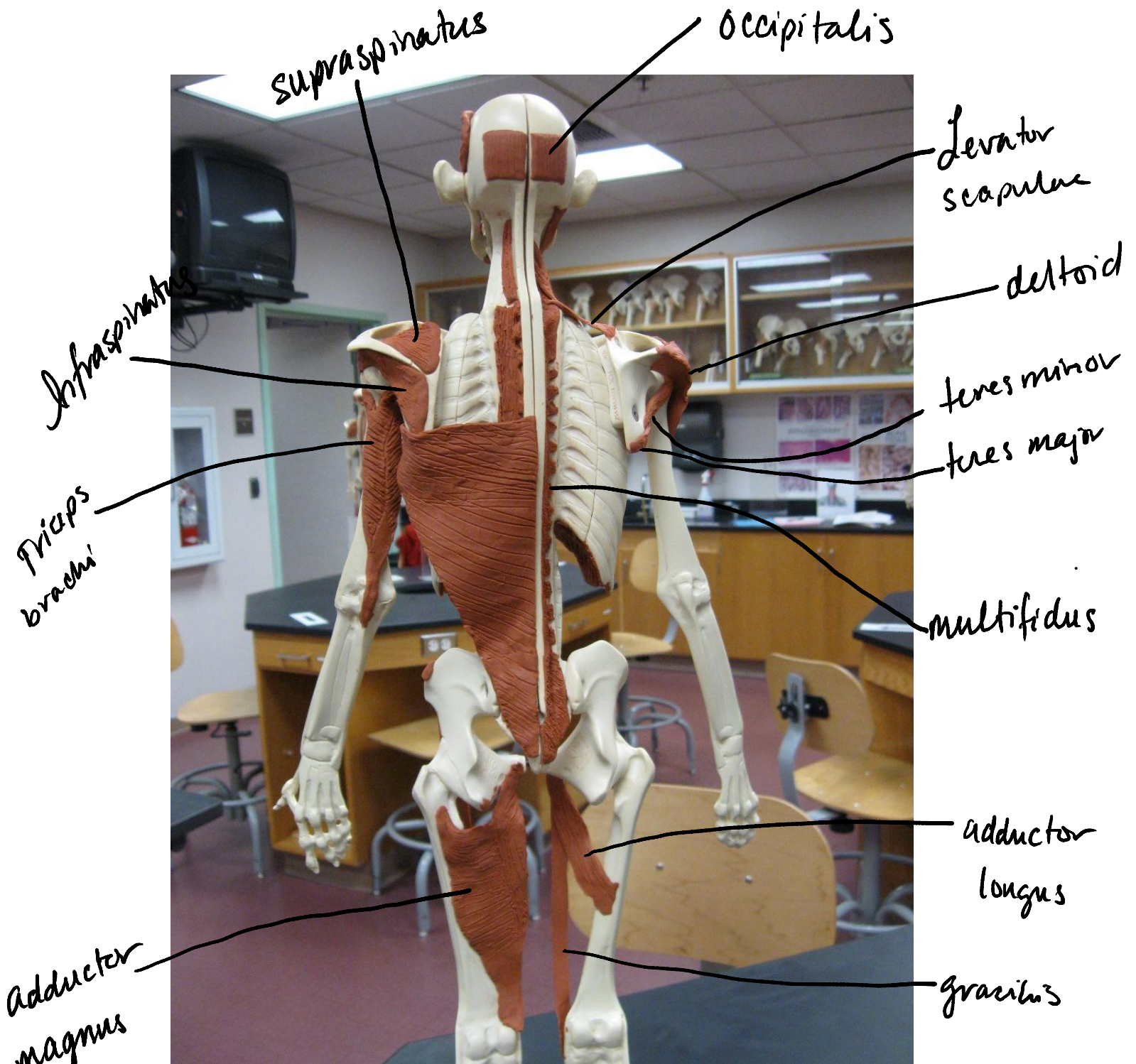

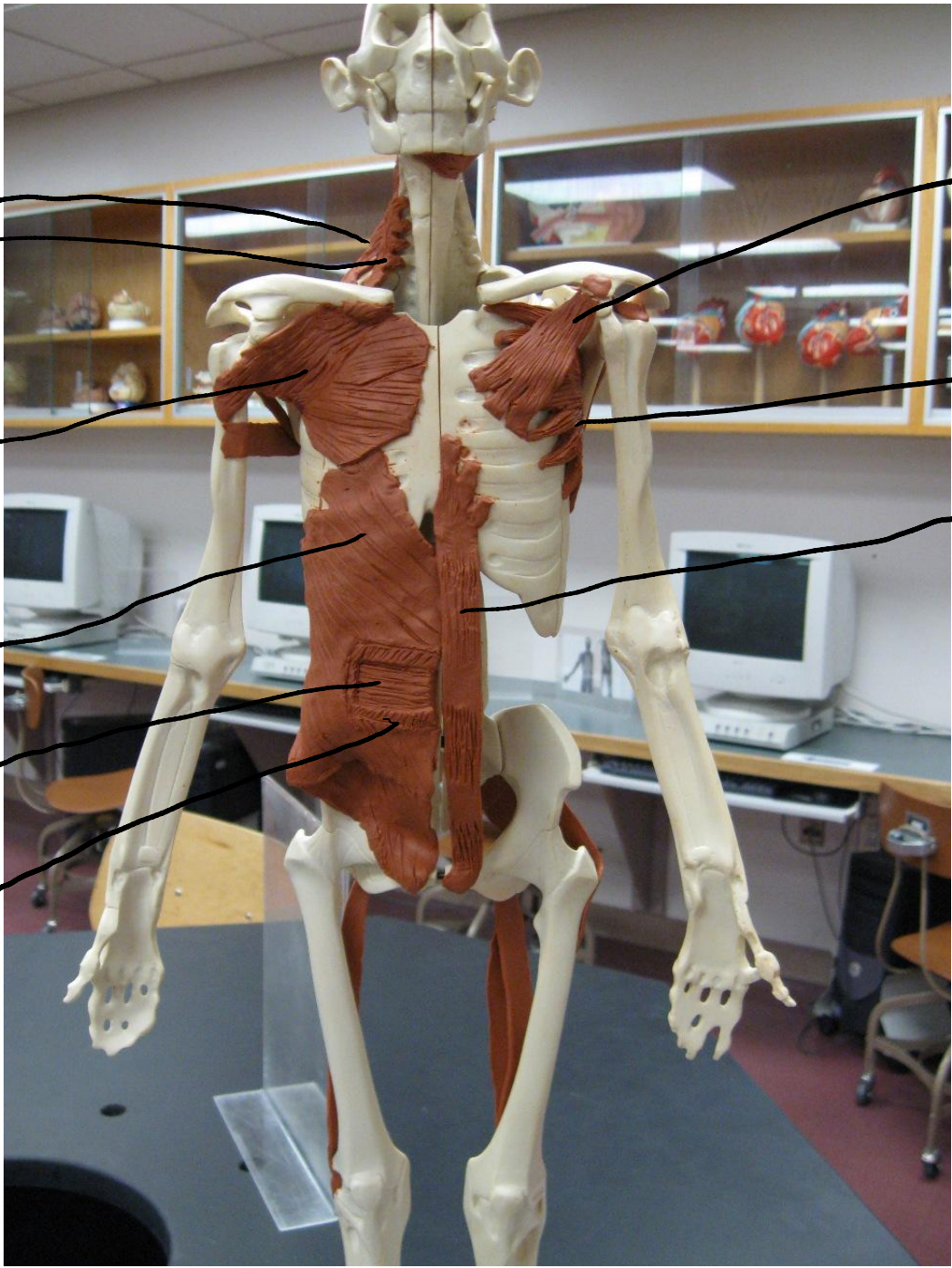

Middle
scalines

anterior
scalines

pectoralis
Major

External
oblique

Transversus
Abdominis

Internal
oblique

pectoralis
minor

Serratus
anterior

rectus
abdominis

