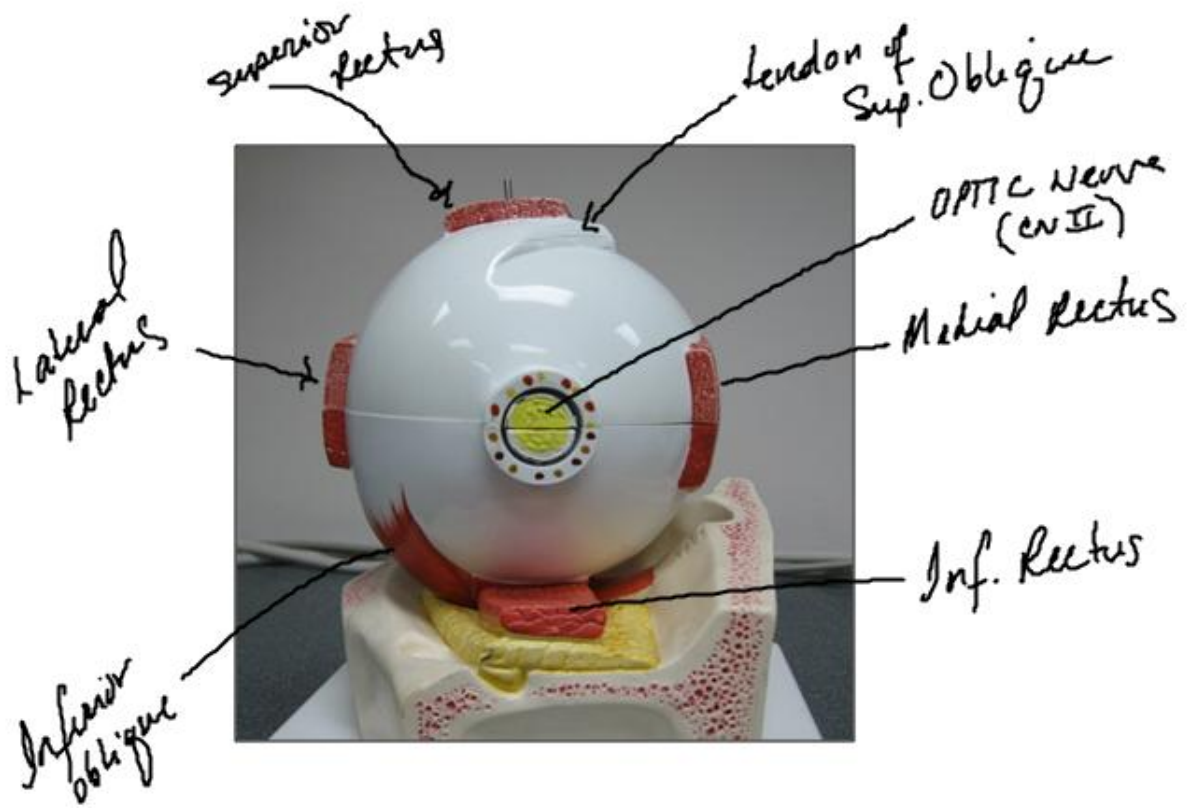
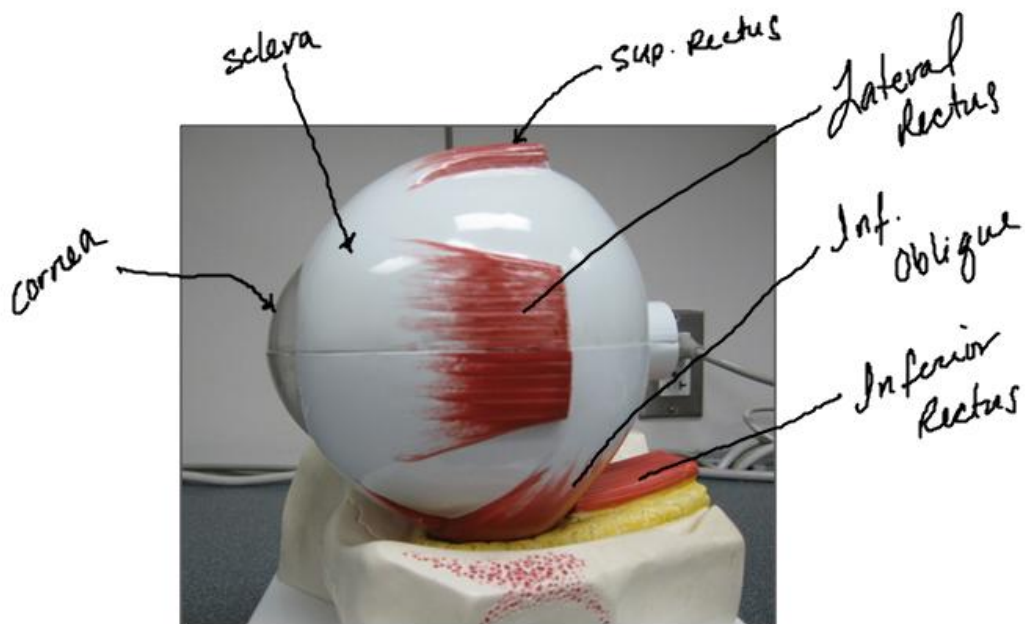
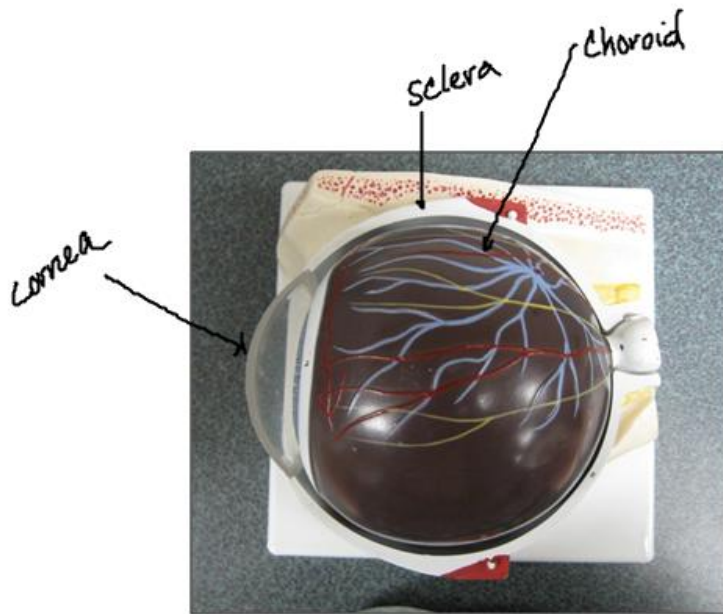
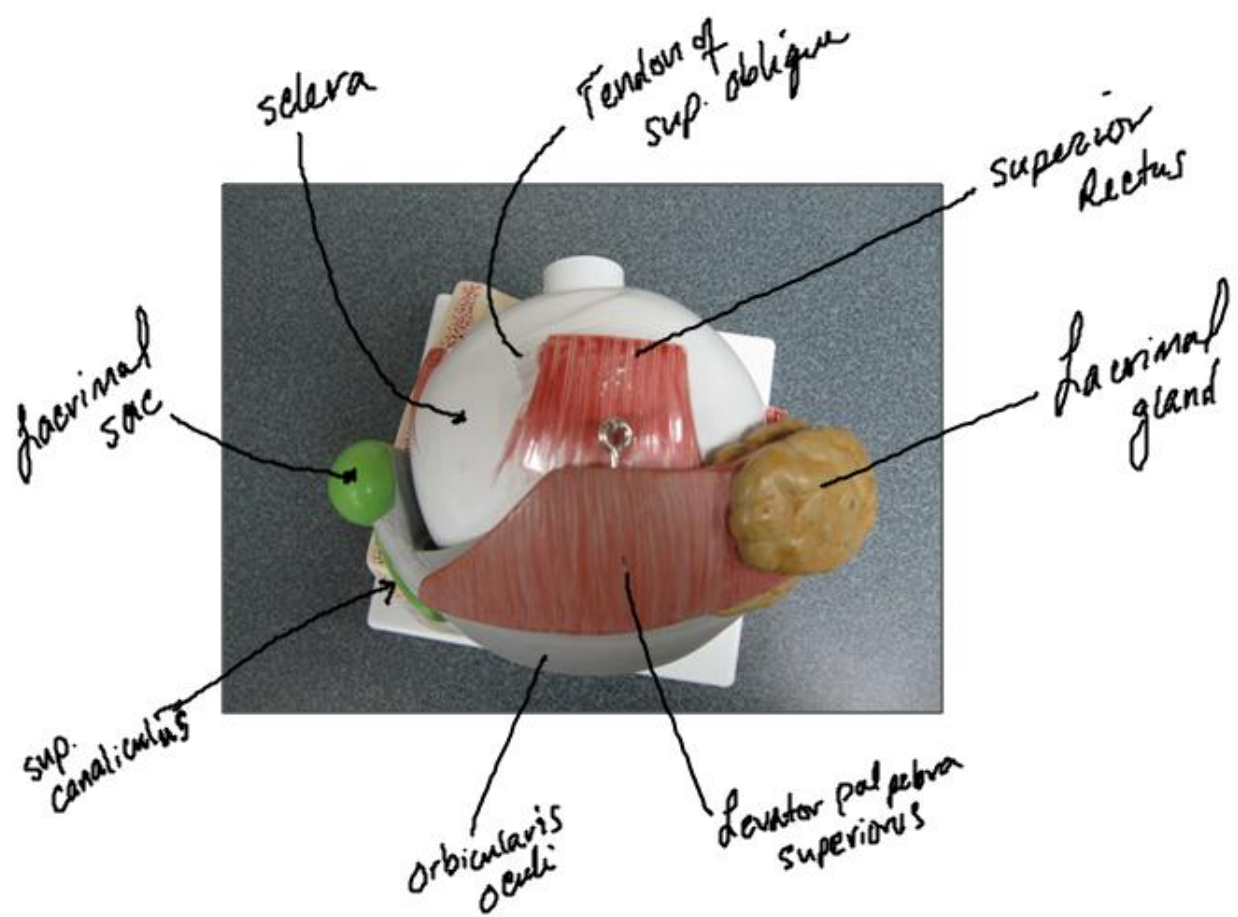


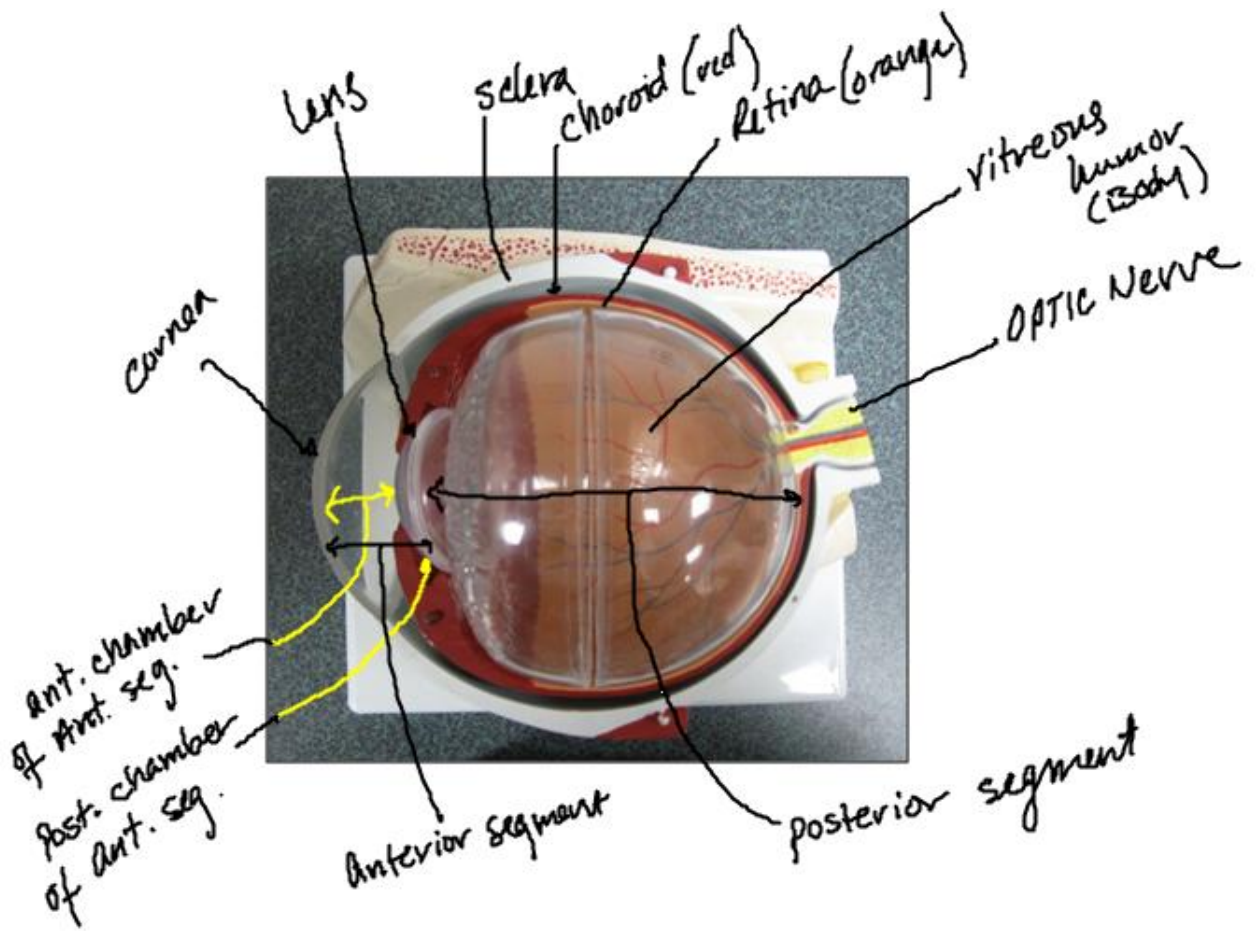


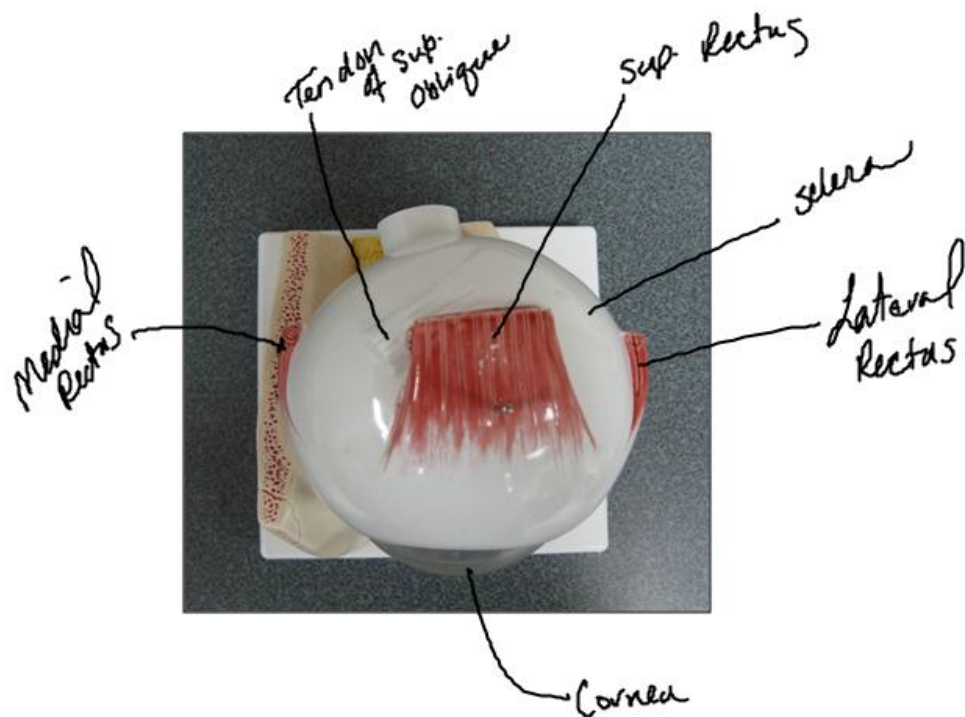
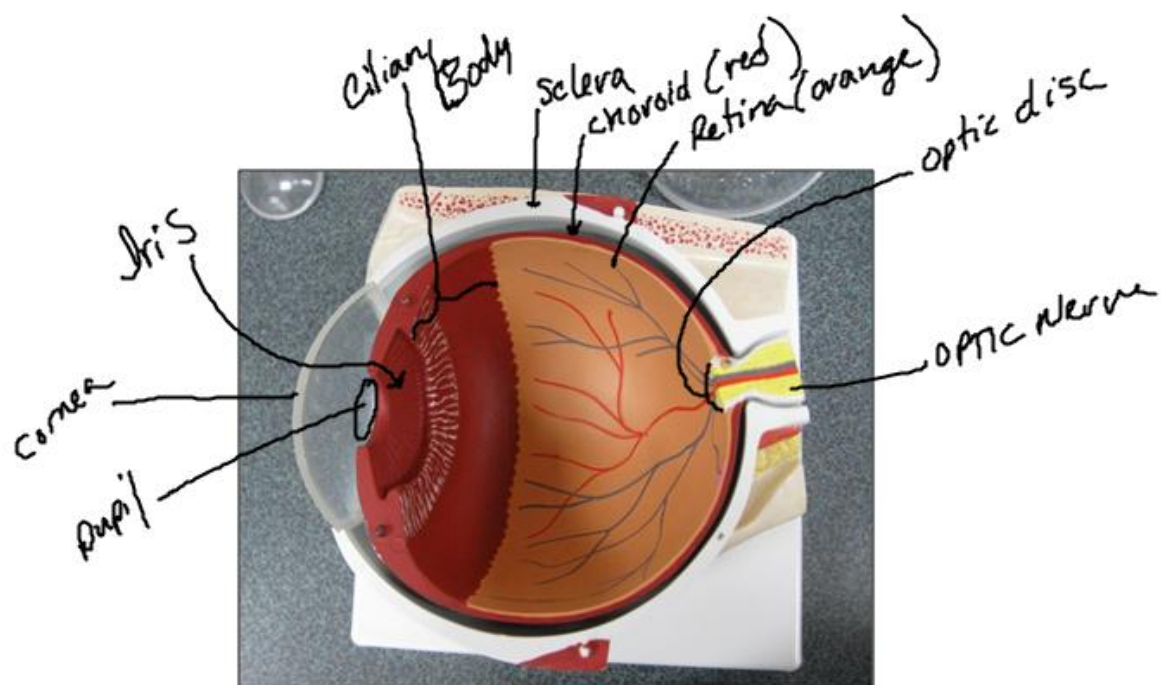


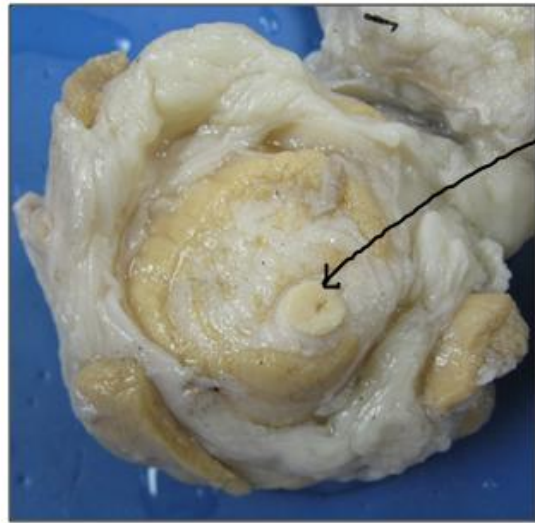




Optic
Nerve



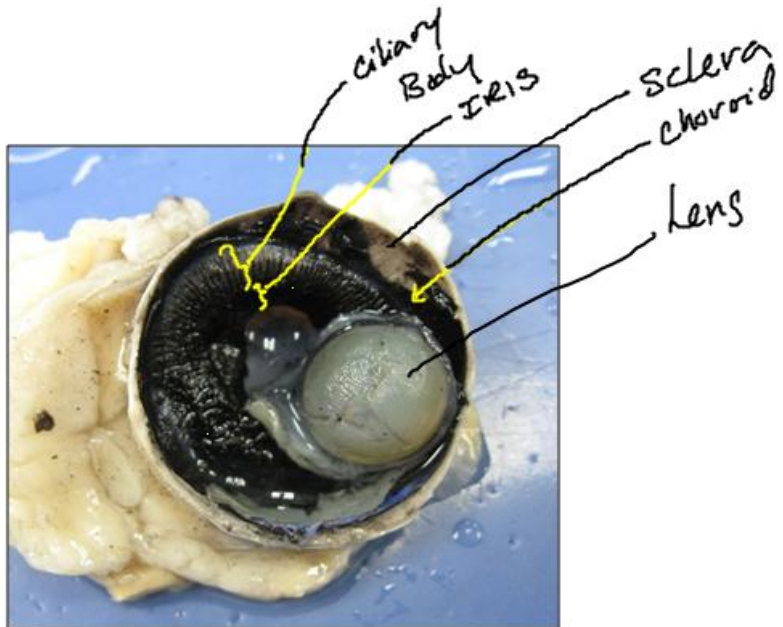

Ciliary
Body
IRIS

Sclera
choroid

Lens



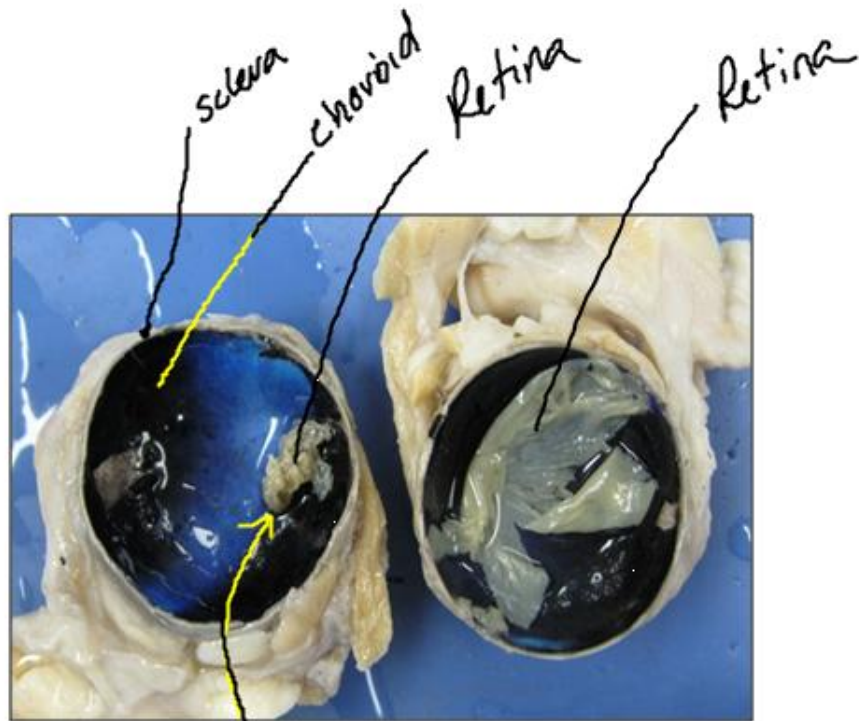

Optic Disc
(retina is stuck
to this spot; axons
to this spot; axons
leaving back of
eye)

