

Brachiocephalic trunk

L. common carotid

L. subcl. artery

aortic arch

Descending aorta

Rt. pulm. artery

Left pulm. artery

p. pulm. veins

p. pulm. trunk

asc. aorta

Rt. & L. Brachiocephalic veins

sup. vena cava



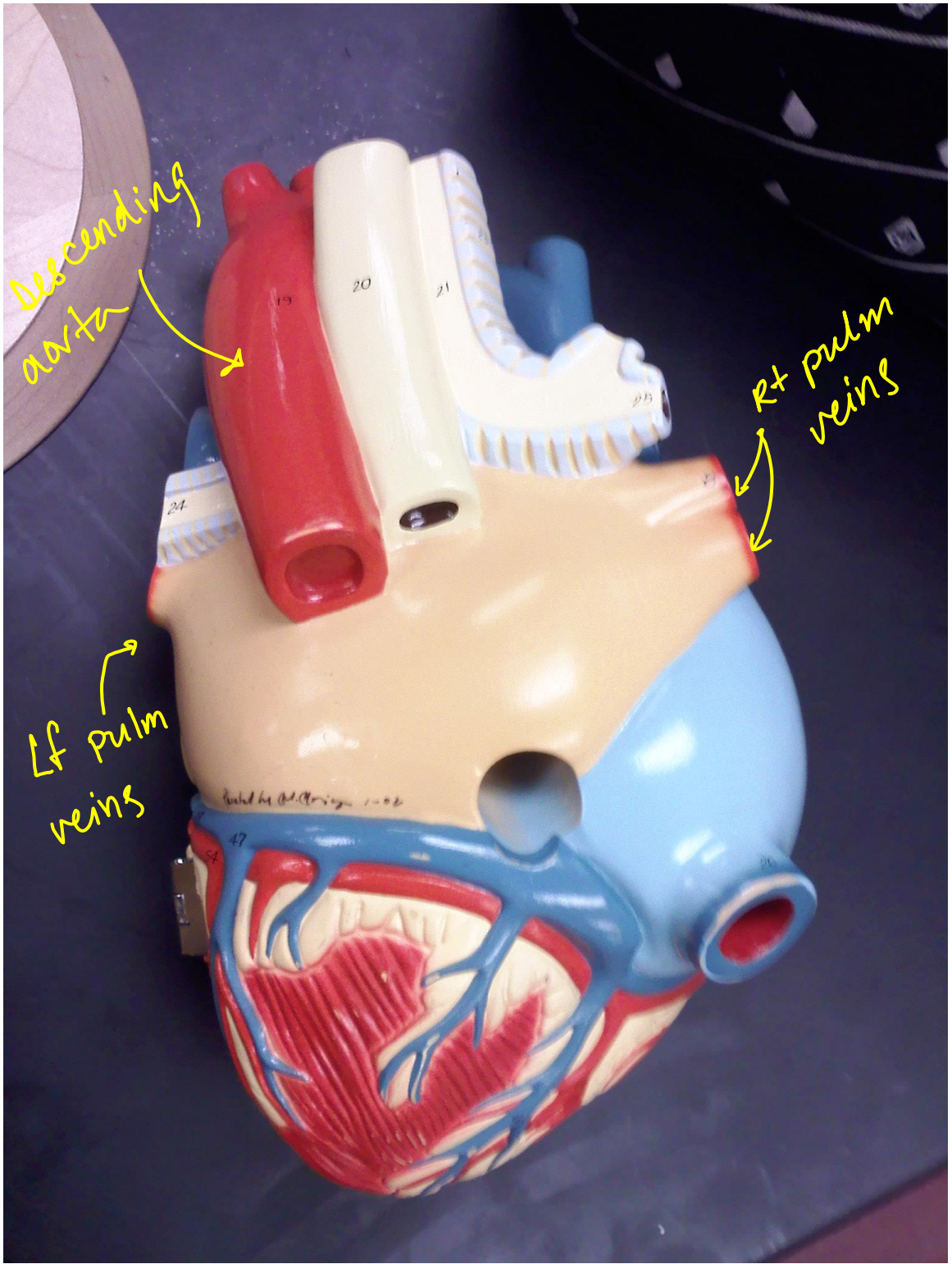

Descending  
aorta

R+ pulm  
veins

Lf pulm  
veins



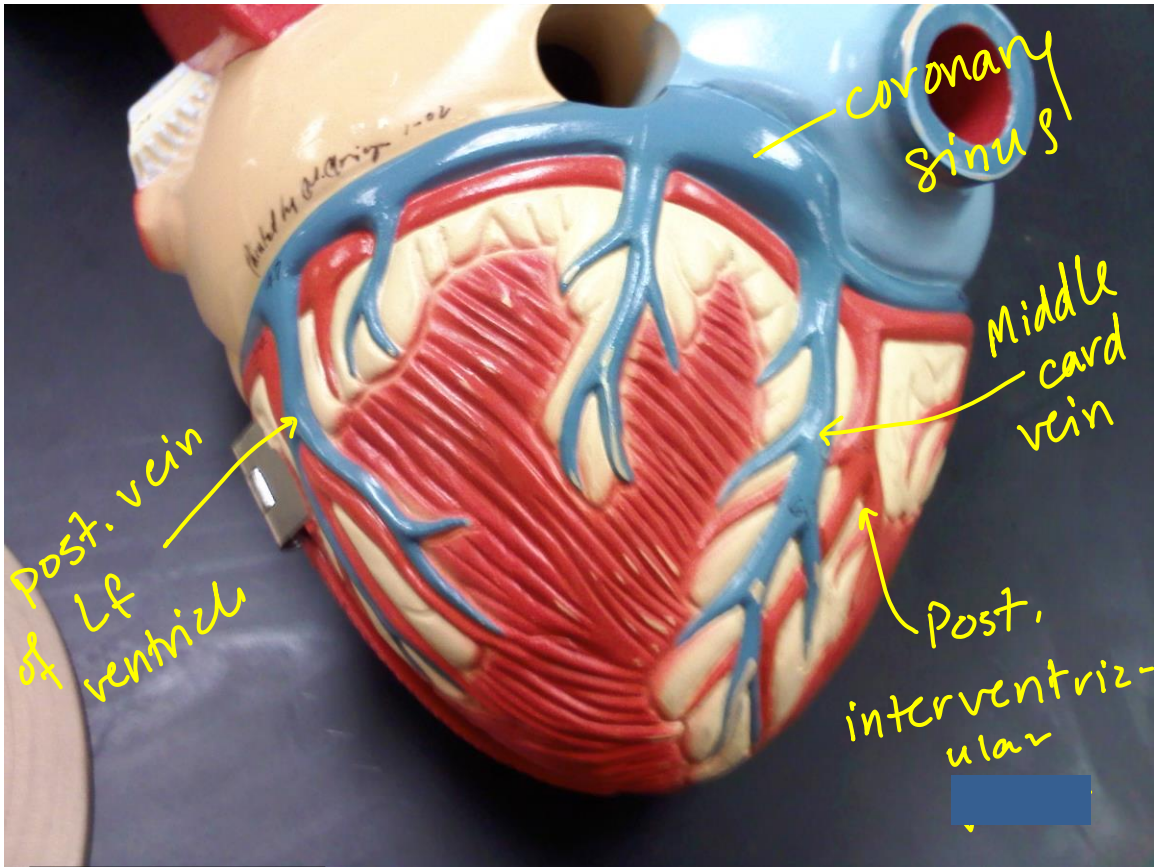

coronary sinus

Middle card vein

post. vein of Lf ventricle

Post. interventricular

POST. VIEW

